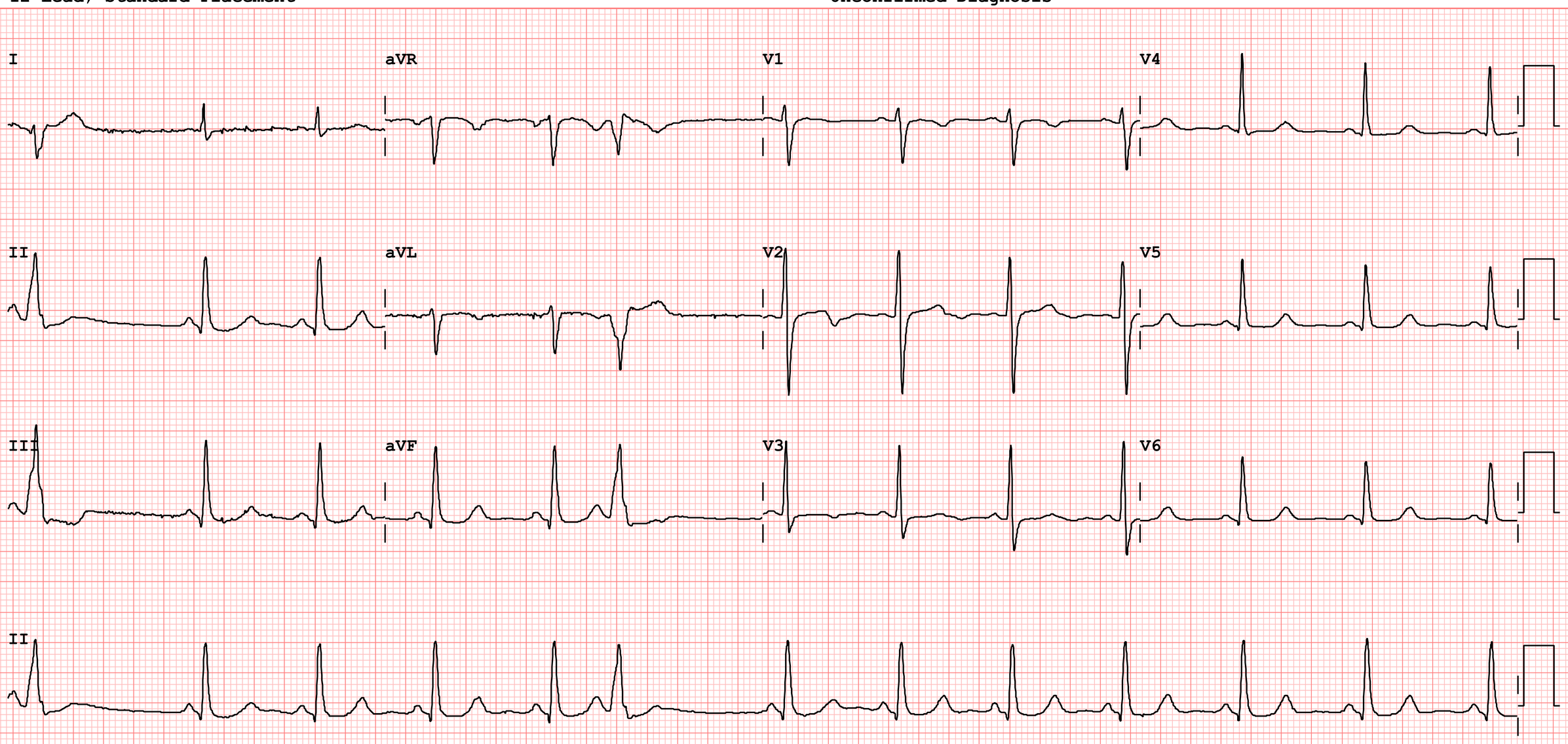
SURAVARAM VIJAYA 15/07/2021 13:51:37

60 Years Female SRINIVASA HEART CENTRE,HNK,WGL.

Rate	78	. SINUS RHYTHM	.....normal P axis, V-rate 50- 99
RR	769	. MULTIPLE VENTRICULAR PREMATURE COMPLEXES	.....V complexes w/ short R-R intervls
PR	135	. BORDERLINE RIGHT AXIS DEVIATION	.....QRS axis (81, 90)
QRSD	102		
QT	397		
QTcB	453		
QTcF	433		
--AXIS--			
P	74		
QRS	82		
T	71		

- ABNORMAL ECG -

12 Lead; Standard Placement Unconfirmed Diagnosis



Device: Speed: 25 mm/sec Limb: 10 mm/mV Chest: 10.0 mm/mV F 60~ 0.15-150 Hz 100B CL P?